Superficial Veins of the Head and Neck



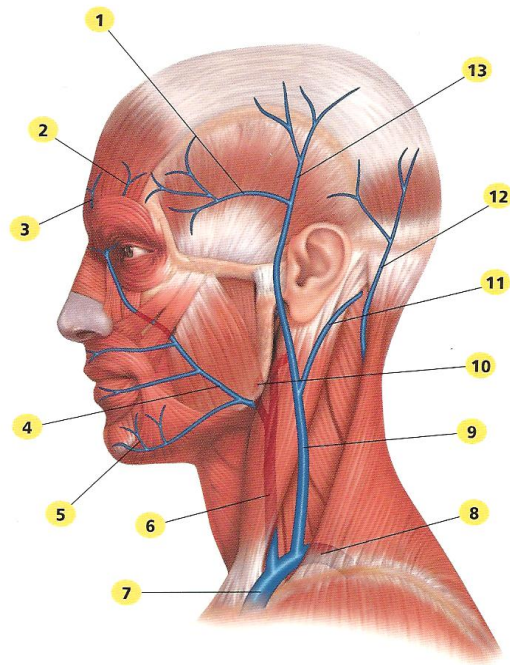

Superficial Veins of the Head and Neck—
lateral view

Superficial Veins of the Head and Neck— lateral view

1. Anterior branch of superficial temporal vein
2. Supraorbital vein
3. Supratrochlear vein
4. Facial vein
5. Submental vein
6. Internal jugular vein
7. Brachiocephalic vein

8. Subclavian vein
9. External jugular vein
10. Retromandibular vein
11. Posterior auricular vein
12. Occipital vein
13. Posterior branch of superficial temporal vein