BONES OF THE CRANIUM



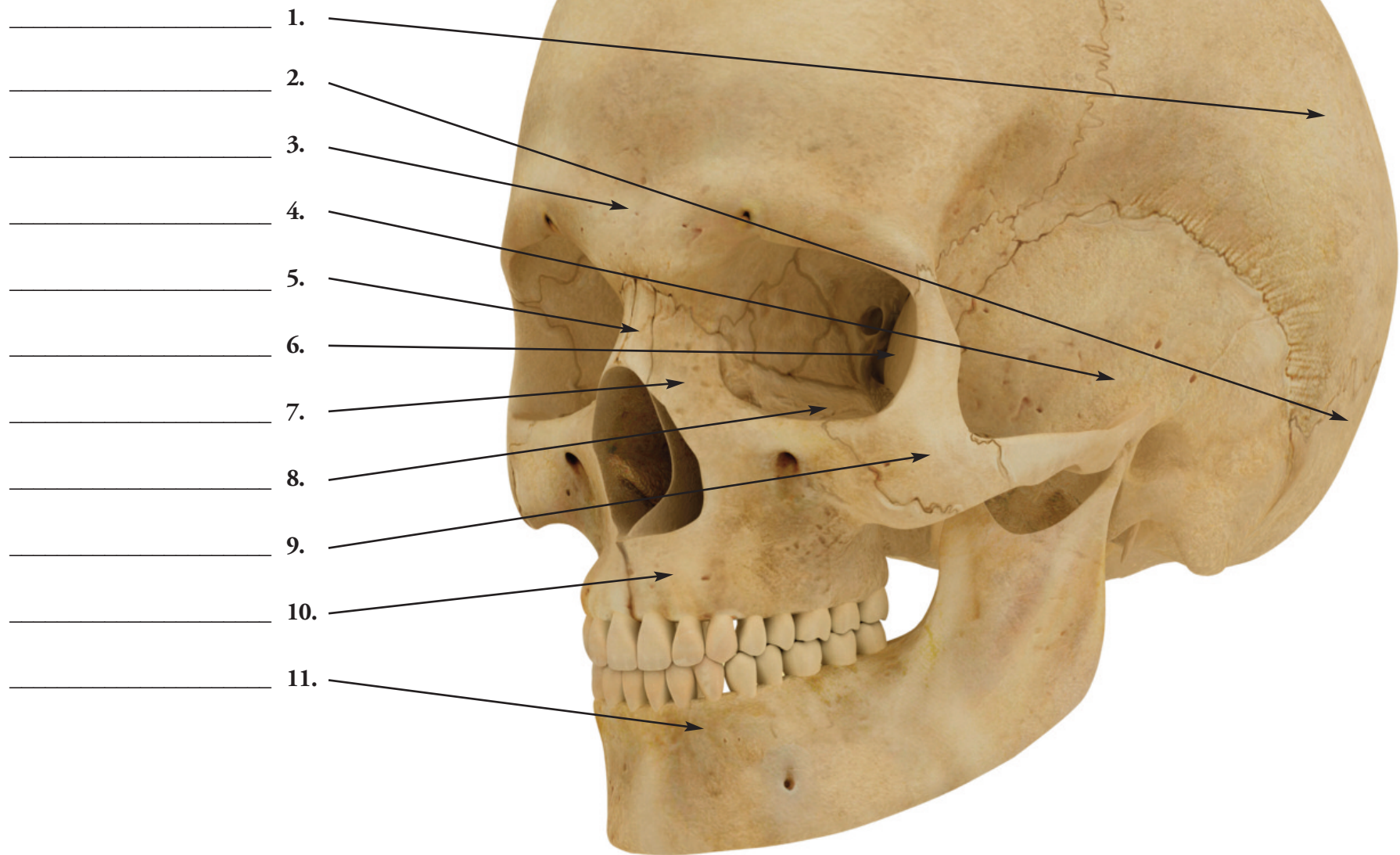

BONES OF THE CRANIUM

Ethmoid bone

Frontal bone

Parietal bones

Lacrimal bone

Mandible

Maxillae

Nasal bone

Occipital bone

Sphenoid bone

Temporal bone

Zygomatic

