Superficial Arteries of the Head and Neck



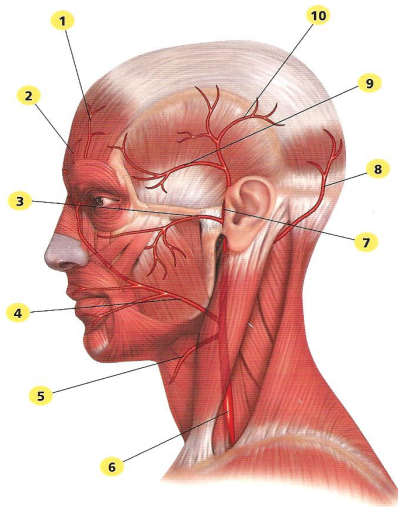

Superficial Arteries of the Head and Neck—
lateral view

Superficial Arteries of the Head and Neck— lateral view

- | | |
|-------------------------------|--|
| 1. Supraorbital artery | 7. Superficial temporal artery |
| 2. Supratrochlear artery | 8. Occipital artery |
| 3. Transverse facial artery | 9. Anterior branch of
superficial temporal artery |
| 4. Facial artery | 10. Posterior branch of
superficial temporal artery |
| 5. Transverse cervical artery | |
| 6. External carotid artery | |